Case performed by Dr. Feriduni - 8618 FU in 2 procedures

FUE's performed on a 47-year old Caucasian male with

- NW NW VI, Class N
- Donor density of 92 FU/cm² occipital, 88 FU/cm² parietal, 76 FU/cm² temporal
- Hair diameter of ~61-67 microns

Treatment plan

1st Follicular Unit Extraction to attain an aesthetic reconstruction of the hairline and midhead region. 2nd Follicular Unit Extraction recently performed to rethicken the crown area.

Performed procedures

1st FUE (July 22, 2019) - hairline Follicular Unit Extraction with 4756 FU: * 429 single hair FU

- * 2107 double hair FU
- * 2064 triple hair FU
- * 156 quadruple hair FU

HGI: 2,41

Parallel incisions in custom-sized blades technique (Cutting Edge blades of 0,75-1,0 mm). Extraction performed by WAW-system with a 0.90 mm serrated trumpet punch.

2nd FUE (March 9, 2020) - crown area Follicular Unit Extraction with 3862 FU: * 200 single hair FU

- * 1794 double hair FU
- * 1757 triple hair FU
- * 111 quadruple hair FU

HGI: 2,46

Parallel incisions in custom-sized blades technique (Cutting Edge blades of 0,75-1,0 mm). Extraction performed by WAW-system with a 0.85 mm serrated trumpet punch.

No microscopic preparation of the follicular unit grafts.

Dr. Bijan Feriduni



 $1^{\rm st}$ FUE - Hairline and midhead region - 4756 FU



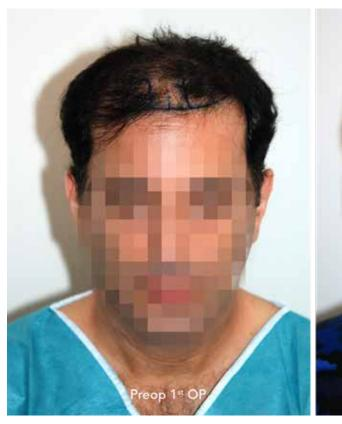

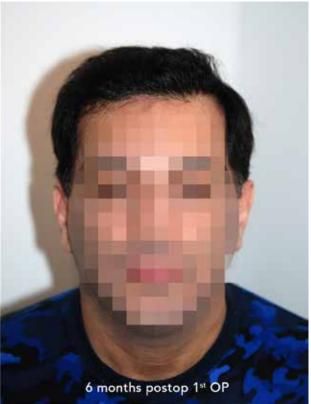



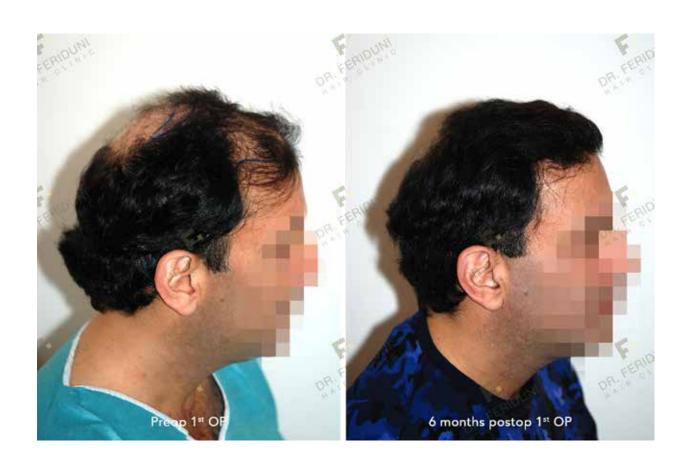



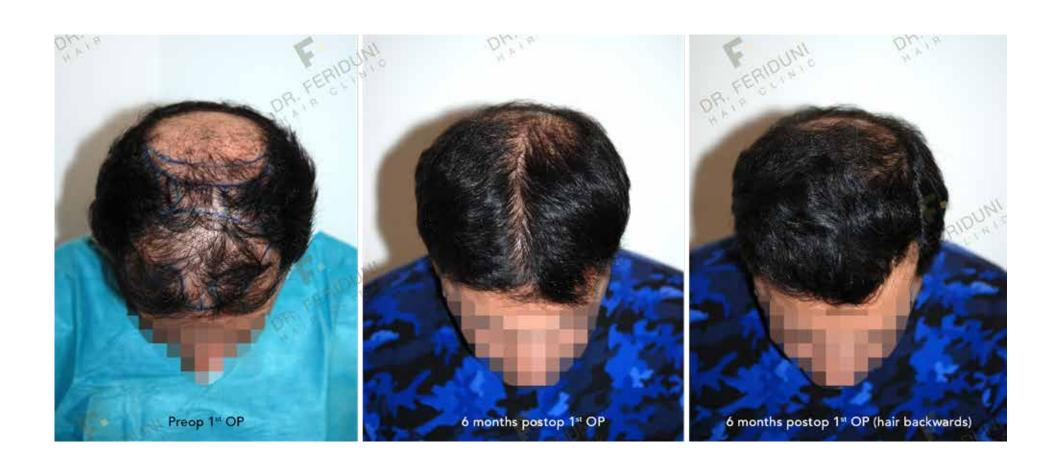



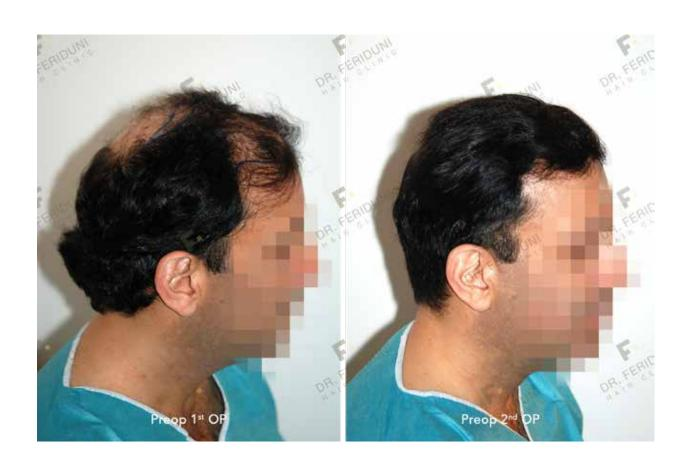



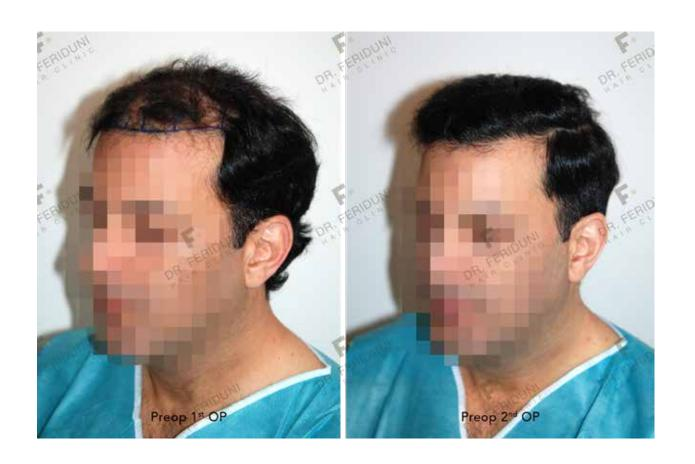



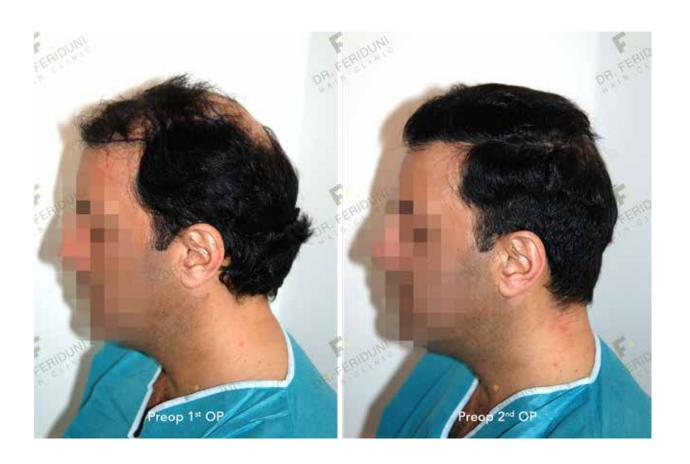







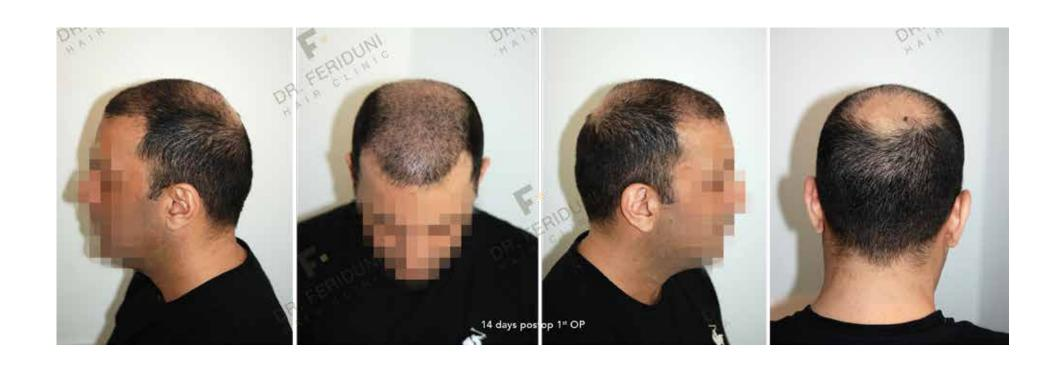



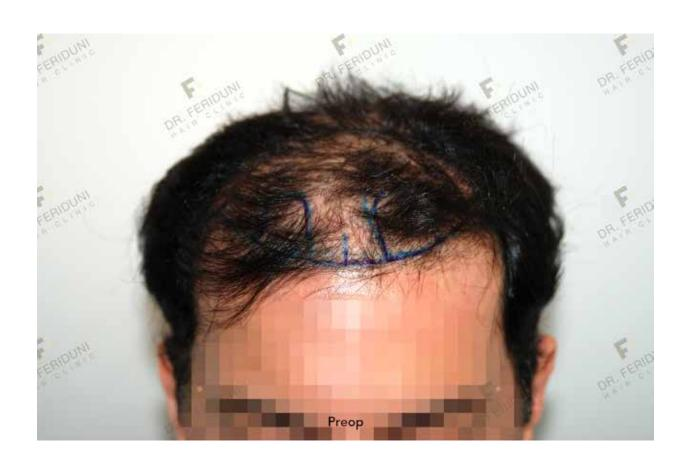



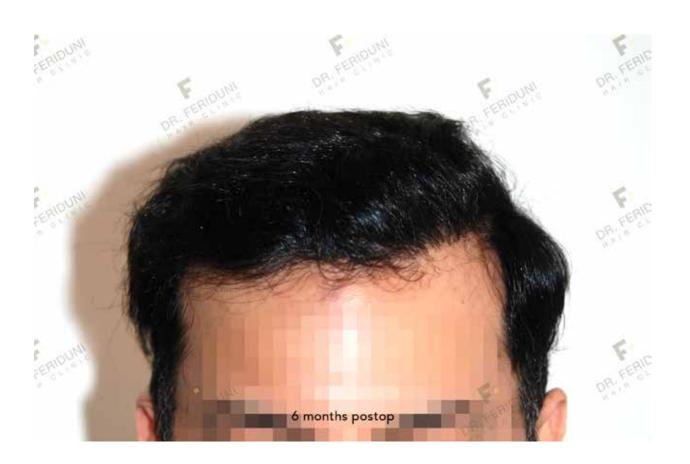



2nd FUE - Crown area - 3862 FU



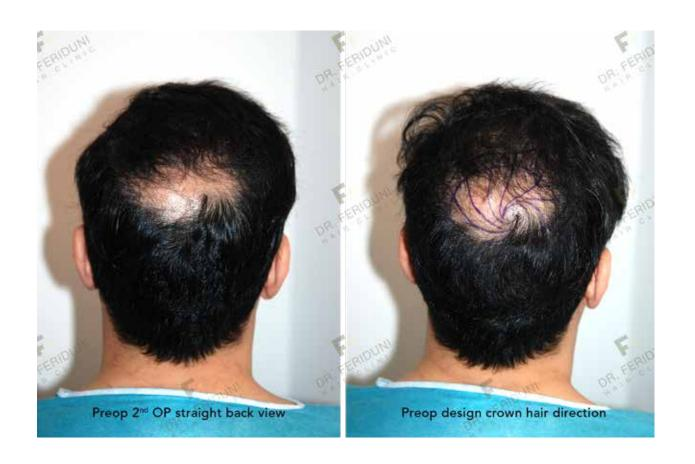



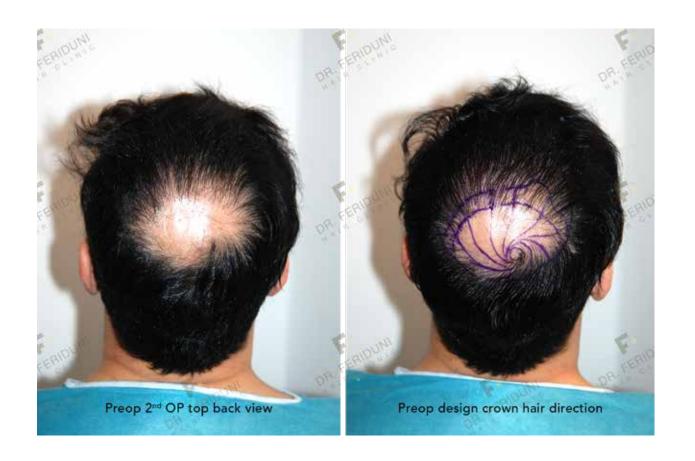



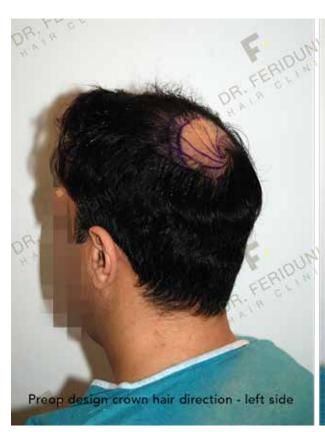

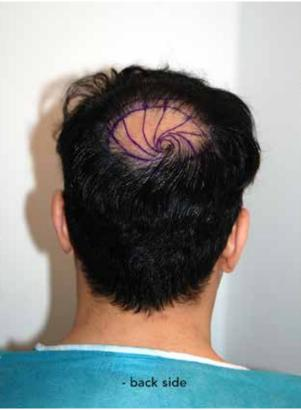

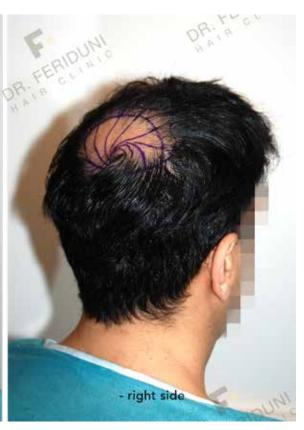



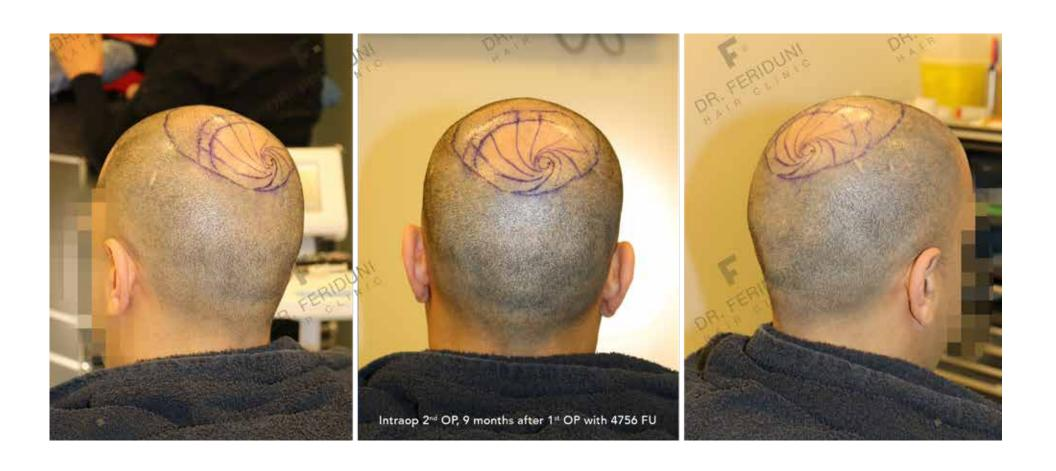







Update on crown area will follow

